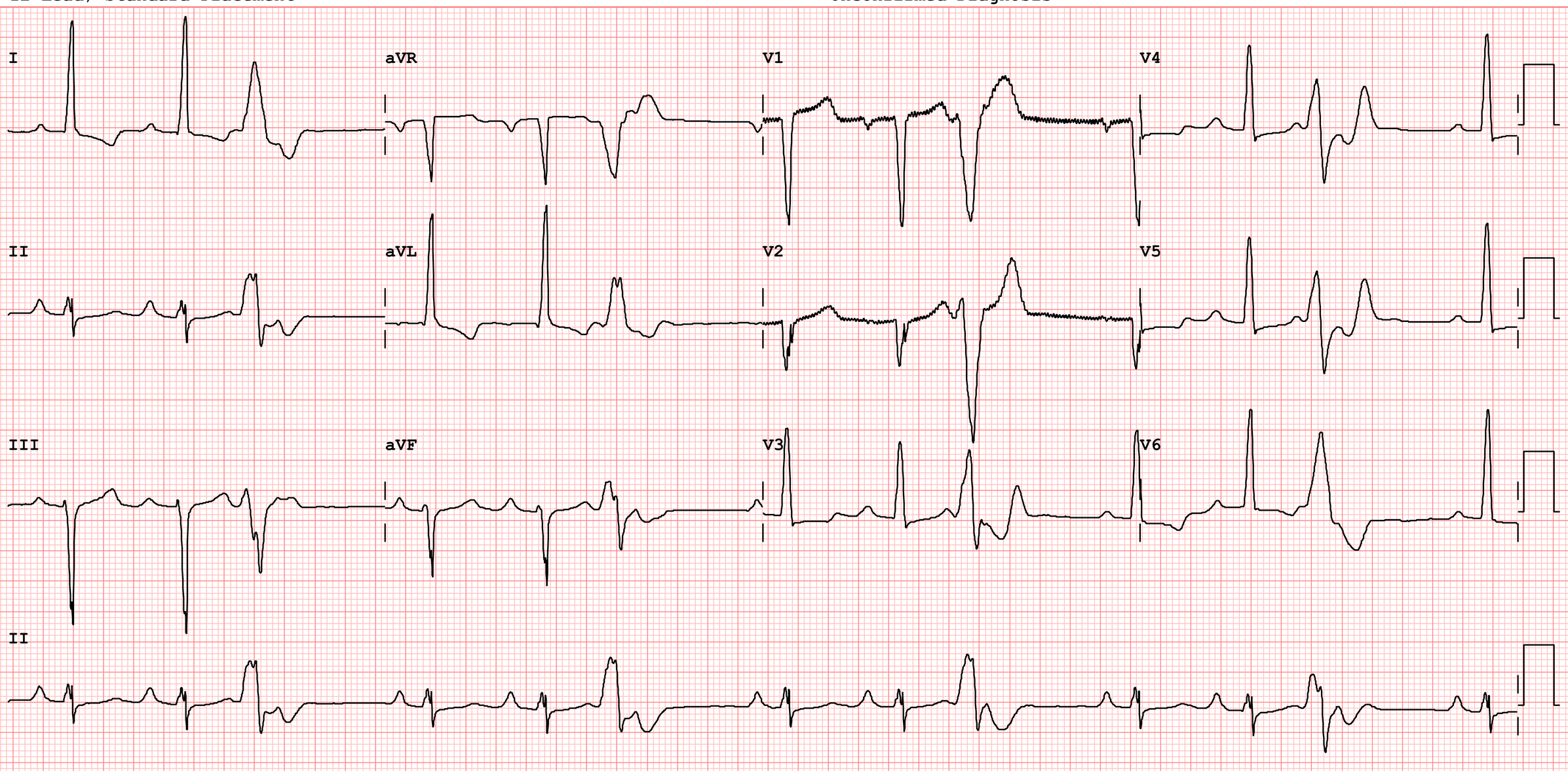
SALIVA DILIPKUMAR 19/12/2020 10:41:07

46 Years Male SRINIVASA HEART CENTRE,HNK,WGL.

Rate	80	. SINUS RHYTHM	normal P axis, V-rate 50- 99
RR	750	. VENTRICULAR TRIGEMINY	trigeminy string>6 w/ V complexes
PR	240	. PROLONGED PR INTERVAL	PR >210, V-rate 50- 90
QRSD	177	. PROBABLE LEFT ATRIAL ENLARGEMENT	P >50mS, <-0.10mV V1
QT	387	. LEFT BUNDLE BRANCH BLOCK	QRSd>120, broad/notched R
QTcB	447		
QTcF	426		
--AXIS--			
P	48		
QRS	-28		
T	136		

- ABNORMAL ECG -

12 Lead; Standard Placement Unconfirmed Diagnosis



Device: Speed: 25 mm/sec Limb: 10 mm/mV Chest: 10.0 mm/mV F 60~ 0.15-150 Hz 100B CL P?